Copyrighted Material

Handbook of Pediatric Anesthesia



PHILIPP J. HOUCK
MANON HACHÉ
LENA S. SUN



HANDBOOK of PEDIATRIC ANESTHESIA

NOTICE

Medicine is an ever-changing science. As new research and clinical experience broaden our knowledge, changes in treatment and drug therapy are required. The authors and the publisher of this work have checked with sources believed to be reliable in their efforts to provide information that is complete and generally in accord with the standards accepted at the time of publication. However, in view of the possibility of human error or changes in medical sciences, neither the authors nor the publisher nor any other party who has been involved in the preparation or publication of this work warrants that the information contained herein is in every respect accurate or complete, and they disclaim all responsibility for any errors or omissions or for the results obtained from use of the information contained in this work. Readers are encouraged to confirm the information contained herein with other sources. For example and in particular, readers are advised to check the product information sheet included in the package of each drug they plan to administer to be certain that the information contained in this work is accurate and that changes have not been made in the recommended dose or in the contraindications for administration. This recommendation is of particular importance in connection with new or infrequently used drugs.

a Lange medical book

HANDBOOK of PEDIATRIC ANESTHESIA

Editors

Philipp J. Houck, MD

Assistant Professor of Anesthesiology Division of Pediatric Anesthesia Department of Anesthesiology Director of Pediatric Liver Transplant Anesthesia New York Presbyterian-Morgan Stanley Children's Hospital Columbia University Medical Center New York, New York

Manon Haché, MD

Assistant Professor of Anesthesiology Division of Pediatric Anesthesia Department of Anesthesiology Director of Pediatric Trauma Anesthesia New York Presbyterian-Morgan Stanley Children's Hospital Columbia University Medical Center New York, New York

Lena S. Sun, MD

Emanuel M. Papper Professor of Pediatric Anesthesiology Chief, Division of Pediatric Anesthesia Vice Chair, Department of Anesthesiology New York Presbyterian-Morgan Stanley Children's Hospital Columbia University Medical Center New York, New York



New York Chicago San Francisco Athens London Madrid Mexico City Milan New Delhi Singapore Sydney Toronto Copyright © 2015 by McGraw-Hill Education. All rights reserved. Except as permitted under the United States Copyright Act of 1976, no part of this publication may be reproduced or distributed in any form or by any means, or stored in a database or retrieval system, without the prior written permission of the publisher.

ISBN: 978-0-07-177208-2

MHID: 0-07-177208-1

The material in this eBook also appears in the print version of this title: ISBN: 978-0-07-176935-8, MHID: 0-07-176935-8.

eBook conversion by codeMantra Version 1.0

All trademarks are trademarks of their respective owners. Rather than put a trademark symbol after every occurrence of a trademarked name, we use names in an editorial fashion only, and to the benefit of the trademark owner, with no intention of infringement of the trademark. Where such designations appear in this book, they have been printed with initial caps.

McGraw-Hill Education eBooks are available at special quantity discounts to use as premiums and sales promotions or for use in corporate training programs. To contact a representative, please visit the Contact Us page at www.mhprofessional.com.

TERMS OF USE

This is a copyrighted work and McGraw-Hill Education and its licensors reserve all rights in and to the work. Use of this work is subject to these terms. Except as permitted under the Copyright Act of 1976 and the right to store and retrieve one copy of the work, you may not decompile, disassemble, reverse engineer, reproduce, modify, create derivative works based upon, transmit, distribute, disseminate, sell, publish or sublicense the work or any part of it without McGraw-Hill Education's prior consent. You may use the work for your own noncommercial and personal use; any other use of the work is strictly prohibited. Your right to use the work may be terminated if you fail to comply with these terms.

THE WORK IS PROVIDED "AS IS." McGRAW-HILL EDUCATION AND ITS LICENSORS MAKE NO GUARANTEES OR WARRANTIES AS TO THE ACCURACY, ADEQUACY OR COMPLETENESS OF OR RESULTS TO BE OBTAINED FROM USING THE WORK, INCLUDING ANY INFORMATION THAT CAN BE ACCESSED THROUGH THE WORK VIA HYPERLINK OR OTHERWISE, AND EXPRESSLY DISCLAIM ANY WARRANTY, EXPRESS OR IMPLIED, INCLUDING BUT NOT LIMITED TO IMPLIED WARRANTIES OF MERCHANTABILITY OR FITNESS FOR A PARTICULAR PURPOSE. McGraw-Hill Education and its licensors do not warrant or guarantee that the functions contained in the work will meet your requirements or that its operation will be uninterrupted or error free. Neither McGraw-Hill Education nor its licensors shall be liable to you or anyone else for any inaccuracy, error or omission, regardless of cause, in the work or for any damages resulting therefrom. McGraw-Hill Education has no responsibility for the content of any information accessed through the work. Under no circumstances shall McGraw-Hill Education and/or its licensors be liable for any indirect, incidental, special, punitive, consequential or similar damages that result from the use of or inability to use the work, even if any of them has been advised of the possibility of such damages. This limitation of liability shall apply to any claim or cause whatsoever whether such claim or cause arises in contract, tort or otherwise.

The editors and authors of this Handbook would like to acknowledge all of our colleagues, patients, and our families for their support and encouragement who made this Handbook a reality. This page intentionally left blank

CONTENTS

Cont	ributorsxi
Prefa	acexiii
1	Introduction (Robert Kazim)
Part	t 1: Airway
2	Tonsillectomy and Adenoidectomy in a Patient With Obstructive Sleep Apnea (Gracie M. Almeida-Chen)
3	Posttonsillectomy Bleeding (Neeta R. Saraiya)
4	Bilateral Myringotomy and Tubes in a Patient With an Upper Respiratory Tract Infection (Neeta R. Saraiya)
5	Cleft Lip and Palate Repair (Gracie M. Almeida-Chen)
6	Epiglottitis (Gracie M. Almeida-Chen)
7	Postoperative Stridor (Gracie M. Almeida-Chen)
8	Subglottic Stenosis (Gracie M. Almeida-Chen)
9	Cystic Hygroma (Susan Y. Lei)
10	Aspirated Foreign Body (Neeta R. Saraiya)
11	Laryngeal Papillomatosis (Neeta R. Saraiya)
12	Difficult Airway Management (Philipp J. Houck)
Part	t 2: Cardiovascular
13	Cardiopulmonary Bypass (Riva R. Ko)
14	Ventricular Septum Defect Repair (Philipp J. Houck)
15	Tetralogy of Fallot (Anthony J. Clapcich)61
16	Single Ventricle Physiology (Riva R. Ko)65
17	Pulmonary Hypertension (Arthur J. Smerling)
18	Cardiac Catheterization After Heart Transplantation (Philipp J. Houck)
Part	t 3: Respiratory
19	Asthma (Gracie M. Almeida-Chen)
20	Bronchopulmonary Dysplasia (Gracie M. Almeida-Chen) 80
21	Croup (Gracie M. Almeida-Chen)
22	Aspiration Pneumonia (Manon Haché)
23	Pulmonary Sequestration (Leila M. Pang, Manon Haché) 90
Part	t 4: Neonates
24	Necrotizing Enterocolitis (Neeta R. Saraiya)
25	Pyloric Stenosis (Philipp J. Houck)
26	Congenital Diaphragmatic Hernia (Neeta R. Saraiya)
27	Tracheoesophageal Fistula (Neeta R. Saraiya)
28	Gastroschisis and Omphalocele (Neeta R. Saraiya)103

viii Contents

29	Duodenal Atresia (Neeta R. Saraiya)105
30	Malrotation (Neeta R. Saraiya)107
31	Meconium Ileus (Leila M. Pang)109
32	Imperforate Anus (Leila M. Pang)111
33	Myelomeningocele (Leila M. Pang) 114
34	Sacrococcygeal Tumor (Leila M. Pang)116

Part 5: Neuro

35	Hydrocephalus (Leila M. Pang)121
36	Status Epilepticus (William S. Schechter)124
37	Chiari Malformation (Riva R. Ko)
38	Muscular Dystrophy (Riva R. Ko)
39	Myotonic Dystrophy (Riva R. Ko)136
40	Spinal Muscular Atrophy (William S. Schechter)140
41	Selective Dorsal Rhizotomy (Riva R. Ko)
42	Myasthenia Gravis (Riva R. Ko)
43	Moyamoya Disease (Riva R. Ko)
44	Tethered Spinal Cord (E. Heidi Jerome)153

Part 6: Hematology/Oncology

45	Wilms'Tumor (Teeda Pinyavat)157
46	Anterior Mediastinal Mass (Teeda Pinyavat)
47	Osteosarcoma (Teeda Pinyavat)163
48	Posttransplant Lymphoproliferative Disorder (Teeda Pinyavat)
49	Sickle Cell Disease (Caleb Ing)169
50	Massive Transfusion (Manon Haché)
51	Methemoglobinemia (Teeda Pinyavat)
52	Heparin-Induced Thrombocytopenia (Caleb Ing)

Part 7: Gastrointestinal Diseases

Part	8: Metabolic Diseases
57	Crohn's Disease (Philipp J. Houck)
56	Liver Transplantation (Philipp J. Houck)
55	Liver Biopsy (Manon Haché)188
54	Control of Upper Gastrointestinal Bleeding (Manon Haché)185
53	Esophagogastroduodenoscopy (Philipp J. Houck)

58	Egg and Soy Allergy (Manon Haché)	. 197
59	Hyperkalemia (Radhika Dinavahi)	. 199

60	Morbid Obesity (Tatiana Kubacki)	. 201
61	Mitochondrial Diseases (Teeda Pinyavat)	. 204
62	Diabetes Mellitus (Manon Haché)	. 207
Par	t 9: Musculoskeletal	
63	Hip Osteotomy (Susumu Ohkawa)	. 213
64	Shoulder Arthroscopy (Susumu Ohkawa)	
65	Clubfoot (Susumu Ohkawa)	.218
66	Osteogenesis Imperfecta (Philipp J. Houck)	. 222
67	Arthrogryposis (Susumu Ohkawa)	. 224
Par	t 10: Syndromes	
68	Down Syndrome (Tatiana Kubacki, Manon Haché)	. 229
69	DiGeorge Syndrome (Manon Haché)	. 232
70	Pierre Robin Sequence (Gracie M. Almeida-Chen)	.234
71	Treacher Collins Syndrome (Gracie M. Almeida-Chen)	. 237
72	Klippel-Feil Syndrome (Gracie M. Almeida-Chen)	. 240
73	CHARGE Syndrome (Philipp J. Houck)	. 243
74	Cornelia de Lange Syndrome (Radhika Dinavahi)	. 245
75	Epidermolysis Bullosa (Philipp J. Houck)	. 247
76	Kearns-Sayre Syndrome (Radhika Dinavahi)	. 249
77	PHACE Syndrome (Teeda Pinyavat)	. 251
Par	t 11: Off-Site Anesthesia	
78	MRI for Brain Tumor (Riva R. Ko)	. 257
79	CT Scan for Craniosynostosis (William S. Schechter)	. 260
80	SPECT Scan (William S. Schechter)	
81	Gamma Knife Radiosurgery (William S. Schechter)	. 267
Par	t 12: Adults With Congenital Diseases	
82	Adult With Down Syndrome (Susan Y. Lei)	
83	Cystic Fibrosis (Susan Y. Lei)	. 277
84	Fontan Physiology (Susan Y. Lei)	
85	Eisenmenger Syndrome (Susan Y. Lei)	
86	Juvenile Idiopathic Arthritis (Susan Y. Lei)	. 287
Par	t 13: Pain	
87	Pain Management After Scoliosis Repair (John M. Saroyan)	. 293
88	Postoperative Pain Management in Sickle Cell Disease for Laparoscopic Cholecystectomy (Mary E. Tresgallo)	. 295
89	Intravenous Patient-Controlled Analgesia (Mary E. Tresgallo)	298

x Contents

Appendix

1	Pediatric Anesthesiology Suggested Drug Dosages	
	(Philipp J. Houck)	03
2	Pediatric Sizing Chart (Philipp J. Houck)3	310
3	Pediatric Critical Events Checklists 3	313
ndex		39

CONTRIBUTORS

Gracie M. Almeida-Chen, MD, MPH

Assistant Professor of Anesthesiology Division of Pediatric Anesthesia Department of Anesthesiology New York Presbyterian-Morgan Stanley Children's Hospital Columbia University Medical Center New York, New York

Anthony J. Clapcich, MD

Associate Professor of Anesthesiology Division of Pediatric Anesthesia Department of Anesthesiology Director of Difficult Airway Simulation Program Director of Pediatric Cardiothoracic Anesthesia New York Presbyterian-Morgan Stanley Children's Hospital Columbia University Medical Center New York, New York

Radhika Dinavahi, MD

Anesthesiologist Miller Children's Hospital/Long Beach Memorial Hospital Long Beach, California

Manon Haché, MD

Assistant Professor of Anesthesiology Division of Pediatric Anesthesia Department of Anesthesiology Director of Pediatric Trauma Anesthesia New York Presbyterian-Morgan Stanley Children's Hospital Columbia University Medical Center New York, New York

Philipp J. Houck, MD

Assistant Professor of Anesthesiology Division of Pediatric Anesthesia Department of Anesthesiology Director of Pediatric Liver Transplant Anesthesia New York Presbyterian-Morgan Stanley Children's Hospital Columbia University Medical Center New York. New York

Caleb Ing, MD, MS

Assistant Professor of Anesthesiology Division of Pediatric Anesthesia Department of Anesthesiology New York Presbyterian-Morgan Stanley Children's Hospital Columbia University Medical Center New York, New York

E. Heidi Jerome, MD

Associate Professor of Anesthesiology and Pediatrics Division of Pediatric Anesthesia Department of Anesthesiology Medical Director of Therapeutic and Interventional Imaging Unit New York Presbyterian-Morgan Stanley Children's Hospital Columbia University Medical Center New York, New York

Robert Kazim, MD

Professor of Anesthesiology Division of Pediatric Anesthesia Clinical Director, Division of Pediatric Anesthesia Vice Chair for Pediatric Clinical Affairs Department of Anesthesiology New York Presbyterian-Morgan Stanley Children's Hospital Columbia University Medical Center New York, New York

Riva R. Ko, MD

Assistant Professor of Anesthesiology Division of Pediatric Anesthesia Department of Anesthesiology Co-Director of Pediatric Orthopedic Anesthesia New York Presbyterian-Morgan Stanley Children's Hospital Columbia University Medical Center New York, New York

Tatiana Kubacki, MD

Assistant Professor of Anesthesiology Division of Pediatric Anesthesia Department of Anesthesiology New York Presbyterian-Morgan Stanley Children's Hospital Columbia University Medical Center New York, New York

Susan Y. Lei, MD

Assistant Professor of Anesthesiology Division of Pediatric Anesthesia Department of Anesthesiology New York Presbyterian-Morgan Stanley Children's Hospital Columbia University Medical Center New York, New York

Susumu Ohkawa, MD

Staff Anesthesiologist Lenox Hill Hospital New York, New York

Leila M. Pang, MD

Ngai-Jubilee Professor of Anesthesiology Vice Chair for Resident Education Department of Anesthesiology New York Presbyterian-Morgan Stanley Children's Hospital Columbia University Medical Center New York, New York

Teeda Pinyavat, MD

Assistant Professor of Anesthesiology Division of Pediatric Anesthesia Department of Anesthesiology Co-Director of Pediatric Orthopedic Anesthesia New York Presbyterian-Morgan Stanley Children's Hospital Columbia University Medical Center New York, New York

Neeta R. Saraiya, MD

Assistant Professor of Anesthesiology Division of Pediatric Anesthesia Department of Anesthesiology Director of Student Anesthesia Internship Program New York Presbyterian-Morgan Stanley Children's Hospital Columbia University Medical Center New York, New York

John M. Saroyan, MD

Medical Director BAYADA Hospice Norwich, Vermont

William S. Schechter, MD

Professor of Anesthesiology and Pediatrics Division of Pediatric Anesthesia Department of Anesthesiology Director of Pediatric Pain Medicine and Advanced Care Medicine New York Presbyterian-Morgan Stanley Children's Hospital Columbia University Medical Center New York, New York

Arthur J. Smerling, MD

Associate Professor of Pediatrics and Anesthesiology Medical Director of Pediatric Cardiac Critical Care Unit New York Presbyterian-Morgan Stanley Children's Hospital Columbia University Medical Center New York, New York

Lena S. Sun, MD

Emanuel M. Papper Professor of Pediatric Anesthesiology Chief, Division of Pediatric Anesthesia Vice Chair, Department of Anesthesiology New York Presbyterian-Morgan Stanley Children's Hospital Columbia University Medical Center New York, New York

Mary E. Tresgallo, DNP, MPH, FNP-BC

Assistant Professor of Nursing School of Nursing Columbia University Medical Center New York, New York

PREFACE

The pediatric anesthesiology faculty at Columbia University Medical Center has put together this book as a guide to the practice of clinical anesthesia in neonates, infants, children, and adolescents. The authors are clinicians with considerable experience in the practice of pediatric anesthesiology. They are also teachers of pediatric anesthesiology. Their daily work includes the education and training of residents and fellows in pediatric anesthesiology in a major academic teaching hospital. This book is not "Pediatric Anesthesia for Dummies." Rather, the authors have organized it as a collection of common and important conditions in children. For each condition, the authors outline the pathophysiology, key perioperative considerations, and important management issues. We hope that residents and practicing physicians will find the book useful as they plan to provide anesthesia care for children. This page intentionally left blank

Robert Kazim, MD

This introduction will highlight the key physiological, anatomical, and pharmacological concepts that novices in pediatric anesthesiology will find helpful for understanding current practice in this field.

THE INFANT AIRWAY

Seven anatomical features distinguish the infant airway from the adult.

- 1. The tongue is large in relation to the oral cavity, predisposing infants to airway obstruction and challenging intubation. Infants are obligate nasal breathers until 3-5 months of life. Obstruction of the anterior and/or posterior nares (secondary to nasal congestion, stenosis, or choanal atresia) may cause asphyxia.
- 2. The larynx is positioned higher in the neck (C3-C4) than in adults (C5-C6), allowing for simultaneous nasal breathing and swallowing.

The larynx creates an acute angulation at the base of the tongue, creating the impression of an anterior larynx. Use of a straight laryngoscope blade to lift the base of the tongue and epiglottis, along with external laryngeal pressure, can aid in viewing the larynx during intubation.

- 3. The epiglottis is Ω -shaped and protrudes posteriorly over the larynx at a 45° angle; it may be difficult to lift during laryngoscopy.
- 4. The vocal cords attach anteriorly, which is more caudal and predisposes to catching the tip of the endotracheal tube in the anterior commissure during intubation.
- 5. The cricoid cartilage is conically shaped and is the narrowest portion of the upper airway (true for the first decade of life) (Fig. 1-1).

Precise endotracheal tube sizing is critical to avoid cricoid edema and postintubation croup. A pressure leak should be no greater than 18-20 cm H₂O. Newer high-volume–low-pressure cuffed endotracheal tubes for infants avoid repeated laryngoscopies to determine the most appropriate endotracheal tube size.

Given that resistance to airflow is inversely proportional to radius to the fourth power, a 1-mm reduction in airway diameter increases resistance to airflow by 16-fold in the infant airway.

6. The tonsils and adenoids are small in the neonate but reach maximal size in the first 4-5 years of age. Use of continuous positive pressure and/or an oral airway will commonly overcome this obstruction.

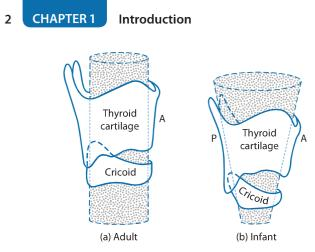

FIGURE 1-1 Schematic of an adult (a) and infant (b) airway. A, Anterior; P, Posterior. [Reprinted from Cote CJ, Todres ID. The pediatric airway. In: Ryan JF, Todres ID, Cote CJ, et al, eds. *A Practice of Anesthesia for Infants and Children*. Philadelphia, PA: WB Saunders; 1986:35-58, with permission from Elsevier.]

7. The occiput is large. When the infant is placed on a flat surface, extreme neck flexion will cause airway obstruction. A small roll placed behind the baby's shoulders will reduce neck flexion and aid in maintaining the airway.

PEDIATRIC RESPIRATORY PHYSIOLOGY

TARLE 1.1 DECRIPATORY SYSTEM DEVELOPMENT

LOWER AIRWAY

The alveolar bed is incompletely developed at birth; mature alveoli are seen at 5 weeks of age, with alveolar multiplication with adult morphology being reached by 8 years of life (Table 1-1). Infant lung compliance is

TADLE I-I	RESPIRATORT STSTEM DEVELOPMENT			
Age				
24 weeks ges	tation	Gas exchanging surface forms Surfactant production begins		
Newborn		Decreased reserve because of: • Increased oxygen consumption • Decreased FRC		
60 weeks pos	stconception	Increased risk of postoperative apnea in premature infants until this age		
8 years		Number of alveoli reach adult values		
10 years		Fully muscular pulmonary arteries are seen at the alveolar duct level		
19 years		Fully muscular pulmonary arteries are seen at the level of the alveoli		

Introduction

extremely high due to the absence of elastic fibers; it resembles the emphysematous lung. It is prone to airway collapse and premature airway closure secondary to low elastic recoil.

The cartilaginous rib cage and poorly developed intercostal muscles result in a highly compliant chest wall, leading to inefficient ventilation. The circular configuration of the rib cage (which is ellipsoid in adults) and the horizontally attached diaphragm (which is oblique in adults) lead to poor respiratory mechanics. The chest wall begins to stiffen at 6 months of age, improving the outward recoil of the chest wall.

The diaphragm has fewer Type I muscle fibers (sustained twitch, highly oxidative, and fatigue resistant) and is susceptible to fatigue. The adult diaphragm contains 55%, the neonate 25%, and the preterm only 10% Type I fibers.

LUNG VOLUMES

Functional residual capacity (FRC) in the spontaneously breathing infant is dynamically maintained at 40% of total lung capacity (similar to adults). See Table 1-2. The following mechanisms play a role in dynamically maintaining FRC in the *awake* infant:

- Termination of the expiratory phase before the lung volume reaches FRC, "auto-PEEP"
- Glottic closure during the expiratory phase (grunting), maintaining lung volumes
- Diaphragmatic braking: diminished diaphragmatic activity extending to the expiratory phase
- Tonic activity of the diaphragmatic and intercostal muscles, stiffening the chest wall and maintaining higher lung volumes

Dynamic control of FRC is abolished in the *anesthetized* child. Under apneic conditions, the FRC has been estimated to be reduced to 10% of total lung capacity. The reduced FRC results in reduced intrapulmonary oxygen reserve and rapid hypoxemia in the infant.

TABLE 1-2 AGE-DEPENDENT RESPIRATORY VALUES				
		Neonate	Infant	Child/Adult
Tidal volume (mL/kg)		6-8	6-8	7-8
Respiratory f	requency (bpm)	30-50	20-30	12-16
Minute ventilation (mL/kg/min)		200-260	175-185	80-100
Functional residual capacity (mL/kg)		22-25	25-30	30-45
Total lung capacity (mL/kg)		60	70	80
Metabolic rate (mL/kg/min)		6-8		3-4

NEONATAL APNEA

Apnea is defined as cessation of breathing for 10-15 seconds and can be associated with bradycardia and loss of muscle tone. Apnea is common in premature infants (defined as gestational age <38 weeks) and is related to immature respiratory control mechanisms. This phenomenon is rare in full-term infants. Both theophylline and caffeine have effectively reduced apneic episodes in these infants. Exposure to respiratory depressants, such as inhaled agents, opioids, and benzodiazepines, all induce apnea in this population.

Premature infants less than 58-60 weeks postconceptual age have been shown to be at greater risk of postanesthetic apnea. Apneic episodes have been described up to 12 hours postoperatively.

Use of a regional anesthetic technique, ie, spinal anesthesia, has been advocated in this population, although it has not been shown to reduce the incidence of apnea. Therefore, the need for observation in the perioperative period is not dependent on the anesthetic technique.

NEONATAL HYPOXEMIA

Respiratory control is poorly developed in neonates and preterm infants.

- Increased metabolic demand.
- Prone to upper airway obstruction.
- Immature respiratory control and irregular breathing.
- Hypoxia transiently increases then depresses ventilation.
- Hypoxia depresses hypercapneic ventilatory response.
- Anesthetics abolish mechanisms to maintain FRC.

NEONATAL RENAL FUNCTION

Renal components are incompletely developed at birth, although the formation of nephrons is complete at 36 weeks gestation. Rapid maturation occurs during the first month of life, then these components continue to fully mature over the first year of life:

- Reduced glomerular filtration rate (GFR)-25% of adult
- Inadequate tubular function (adult values reached after 2 years of age)

Neonates have difficulty with *both* volume loading and volume depletion. Volume depletion, though, has more serious implications. Sodium balance is directly related to intake. The administration of sodium-free solutions may lead rapidly to hyponatremia.

BODY COMPOSITION

Water constitutes 75% of the weight of a neonate as compared with 65% of that of a 12-month-old infant and 55% of that of an adult. The reduction in total body water is accompanied by a shift in the distribution of

Signs/Symptoms	Dehydration (%)	Fluid Deficit (mL/kg)
Thirsty, restless	5	50
Poor tissue turgor, sunken fontanelle	10	100
Orthostatic, oliguric, comatose	15	150

TABLE 1-3 ASSESSMENT OF HYDRATION/EXTENT OF DEHYDRATION

fluid from extracellular to intracellular. Fat represents 16% of the body weight of a neonate and increases to 23% by 12 months of age.

Increased fluid requirements occur with:

- Increased metabolic rate
- Increased insensible fluid loss
- Increased obligatory fluid loss

See Table 1-3 for a summary of hydration assessment.

INFANT FLUID REPLACEMENT

Typically 50% of the deficit is replaced over the first hour, with the remaining deficit being replaced over the next 2 hours. Maintenance fluids can be calculated using the 4/2/1 rule.

Surgical procedures involving only mild tissue trauma may entail third space losses of 3-4 mL/kg/h. This ranges up to 10 mL/kg/h in very large abdominal procedures.

VITAL SIGNS

Changes in heart rate, respiratory rate, and blood pressure as the child ages are summarized in Table 1-4.

TABLE 1-4	TYPICAL VITAL SIGNS				
Age	Heart Rate	Systolic BP	Diastolic	BP Respiratory Rate	e
Preterm, first	day 120	50	35	60	
Full term, firs day	st 120	65	45	50	
1 month	160	95	55	40	
3 months	140	95	60	30	
1 year	125	95	60	24	
3 years	100	100	65	24	
8 years	80	105	70	22	
12 years	75	115	75	18	